

Diabetic Infected Heel Ulcer

After last round of antibiotics. Doctor's only solution was to amputate her foot. Now see what clay did.



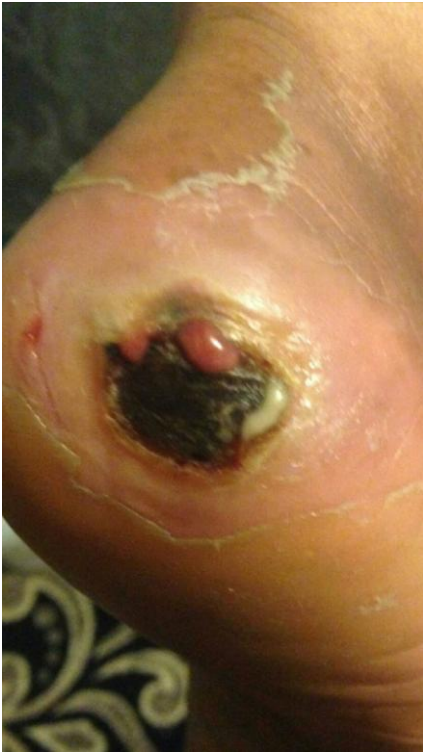

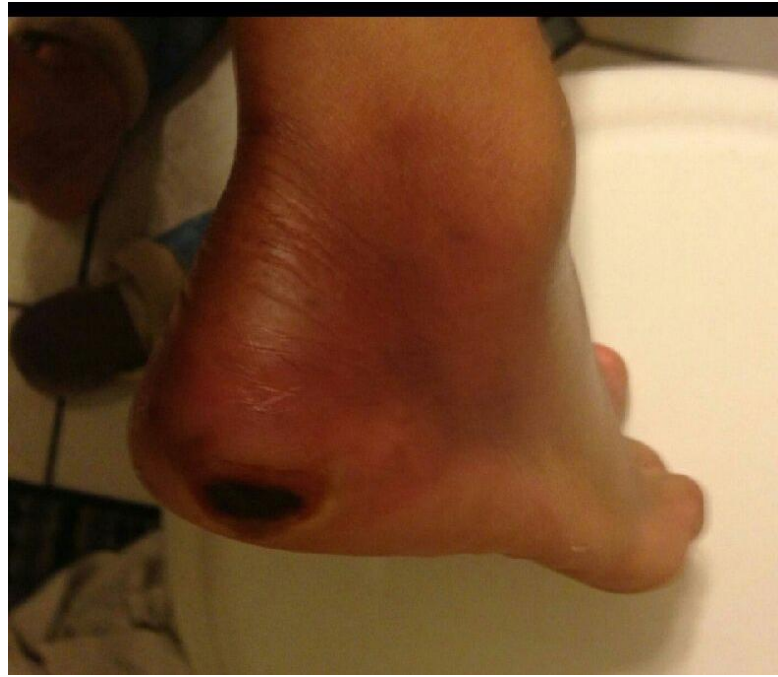

Day 4. of applying clay. Top black layer of gangrene infection gone. Scaly feet. Notice bottom of foot skin thick and dry. Elephant like texture. The clay will slough off the dead tissue and skin and new healthy skin will replace it. .





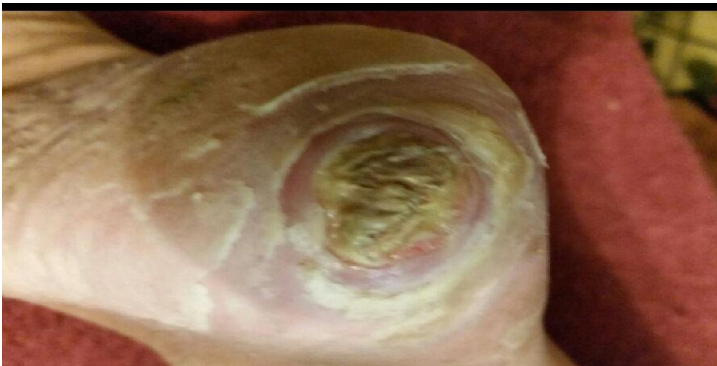

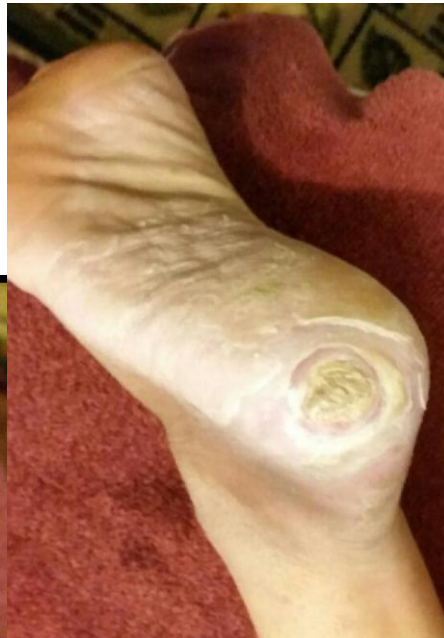

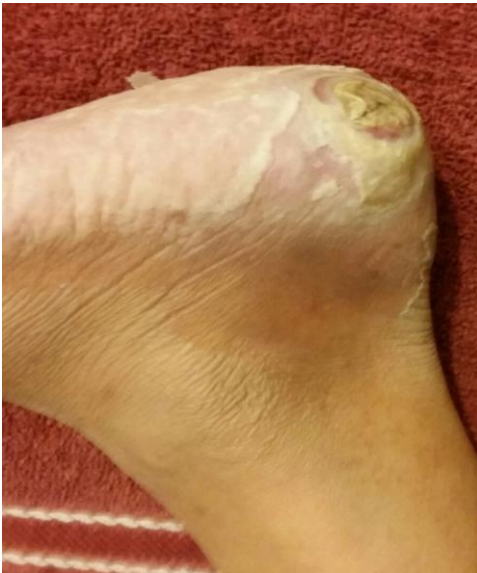

To the left: Improvement two weeks later. Swelling in ankle area down. Dried flakey skin.

Below: 45 more days . (Stopped going to her house because of snake bite). I was not able to document the healing.



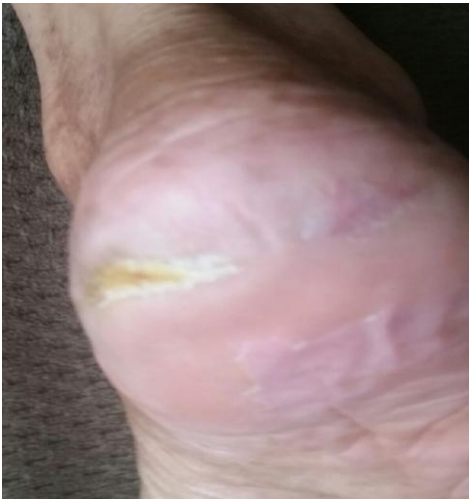

These are pictures after she healed. Notice yellow spot.. another ulcer began erupting and was in process of healing when I took these pictures 45 days from the day of my snake bite.

Notice new skin....new texture and skin on her sole and around ankle and sides. The clay ate the infection into a crater eating all the pus/ infection inward. Then it filled it out. Wish I could have seen it filling out.

